Bones



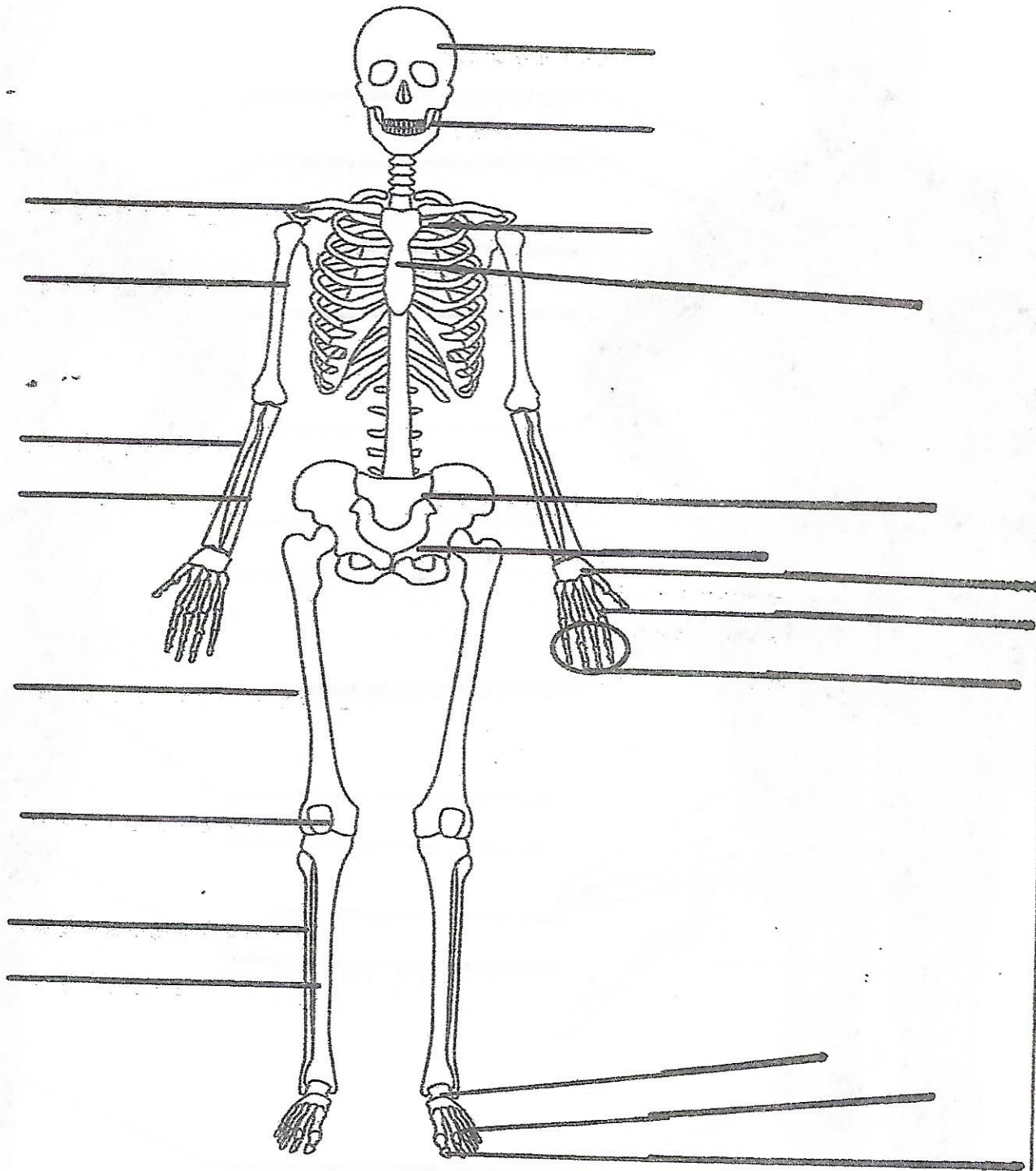

WORD BANK

Clavicle
Humerus
Radius
Ulna

Tarsals
Metatarsals
Phalanges
Pelvis

Sacrum
Carpals
Metacarpals
Phalanges

Cranium
Mandible
Sternum
Ribs

Femur
Patella
Tibia
Fibula